

**"COMPARATIVE STUDY OF COMPLICATIONS IN
CATARACT EXTRACTION WITH AND WITHOUT
ANTERIOR CHAMBER INTRAOCULAR
LENS IMPLANT"**

**THESIS
FOR
MASTER OF SURGERY
(OPHTHALMOLOGY)**



**BUNDELKHAND UNIVERSITY
JHANSI (U. P.)**

1990

BIKRAM SINGH BIST

C E R T I F I C A T E

This is to certify that the work entitled
"COMPARATIVE STUDY OF COMPLICATIONS IN CATARACT
EXTRACTION WITH AND WITHOUT ANTERIOR CHAMBER INTRACOULAR
LENS IMPLANT" which is being submitted for thesis of
M.S. (Ophthalmology) by Dr. BIKRAN SINGH BIST has been
undertaken by the candidate under my supervision and
guidance. He has carried out the work independently
and his observation were periodically checked by me.

He has also completed the required period of
stay in the department.

Dated: Sept., 1989.


(G.D.GUPTA)
M.S.,D.O.M.S.,
Reader and Head,
Department of Ophthalmology,
M.L.B. Medical College,
Jammu.

(SUPERVISOR)

C E R T I F I C A T E

This is to certify that the work entitled
"COMPARATIVE STUDY OF COMPLICATIONS IN CATARACT EXTRACTION
WITH AND WITHOUT ANTERIOR CHAMBER INTRACULAR LENS IMPLANT"
which is being submitted for thesis of M.B. (Ophthalmology)
by Dr. BIKRAM SINGH BIST has been undertaken by the
candidate under my supervision and guidance. He has carried
out the work independently and his observation were
periodically checked by me.

He has also completed the required period of
stay in the department.

Dated: Sept., 1989.

(B.S.JAIN)

M.B.

Lecturer,
Department of Ophthalmology,
M.L.B. Medical College,
Jhansi.

(CO-SUPERVISOR)

ACKNOWLEDGMENTS

It is with profound sense of gratitude that I pay my obeisance to my esteemed and exalted guide and teacher Dr. G.D. Gupta, M.S., D.O.M.S., Reader and Head, Department of Ophthalmology, M.L.B. Medical College, Jhansi, who with his unfathomable knowledge and experience, canny precision and untiring zest for work guided me unflinchingly throughout this humble venture. His firm initiative, timely and constructive criticism, invaluable guidance, divine inspiration and above all a benevolent attitude went a long way toward completion of present work.

Word fail to express my deepest sense of gratitude to Dr. B.S. Jain, M.S., Senior Lecturer, Department of Ophthalmology, M.L.B. Medical College, Jhansi for his constant supervision encouragement and ever helping attitude throughout this study.

I acknowledge with sincere thanks to Dr. V. Misuriya, M.S., Lecturer, Department of Ophthalmology, M.L.B. Medical College, Jhansi for his helpful suggestions and a day to day encouragement with a brotherly attitude.

My heartfelt thanks are also due to my friends and colleagues especially Dr. Satish Chandra, Dr. Umesh Ahirwar and Dr. Surendra Saklani for their valuable assistance in my thesis work.

I have no words to express my gratitude to my wife for her constant moral support in the dreaded days of over work and for extending a helpful hand beyond all limits and expectations.

I am undoubtedly thankful to Mr. H.C. Sharma for his untiring efforts in skilled, neat and faultless typing.

At last but not least to the patients without whose cooperation this study could not be made success. I shall remain thankful for ever.

SUMMARY

Dated: 15 Sept., 1989.

THE BRAHMA GROUP


(BIKRAM SINGH BIST)

CONTENTS

| | <u>PAGE NO.</u> |
|-----------------------------|--------------------------|
| INTRODUCTION | 1-3 |
| REVIEW OF LITERATURE | 4-34 |
| MATERIAL AND METHODS | 35-39 |
| OBSERVATION | 40-49 |
| DISCUSSION | 50-61 |
| CONCLUSION | 62-63 |
| BIBLIOGRAPHY | 64-72 |
| APPENDIX | 73-77 |
| SUMMARY | IN SEPARATE COVER |



INTRODUCTION

INTRODUCTION

Development of cataract is a common problem after the age of fifty years. Hence it is a leading cause of blindness in the old age. The only treatment of the cataract is extraction of cataractous lens by extracapsular or intracapsular extraction method.

Cataractous changes may also occur in the early age of life as a congenital cataract or other stages of life due to different etiologies.

After extraction of the lens, the person becomes highly hypermetropic and accommodation is lost as well. The dioptric system must therefore be supplemented by a strong converging lens, usually +10,000 in previously emmetropic eye.

The spectacles had been conventional method of aphakic correction since long ago.

There are many disadvantages with the aphakic glasses like, magnification of image about 33%, false orientation of distance, ring scotoma, binocular diplopia if the other eye has good vision and spherical aberration.

Apart from it, bearing heavy spectacles are uncomfortable, cosmetically the individual looks awkward and job prospects are also jeopardised.

Many of these problems are overcome by the use of contact lenses, which also have many disadvantages like, difficulty in management and handling by the elderly patient, inability to use for longer period, and chances of loss in active life like drivers, sportmen etc. The magnification at times is unacceptable. The contact lenses can not be worn in dusty environment, dry eye and eyes with filtering operation.

The disadvantages of aphakic glasses or contact lenses are markedly overcome by use of intracocular lens implants. Optically also they are the right replacement of extracocular lens.

There are many types of intracocular lens implants (IOL) in use, of which different types of anterior chamber IOL, iris supported IOL implants and posterior chamber IOL implants are available.

The placing of anterior chamber IOL implant is an easier procedure and can be easily adopted without sophisticated equipment and instrument especially in small hospitals.

The intracocular lens implants have been reported to show high incidence of complications in relation to the conventional methods. The present study has been undertaken to compare the complications in cases of cataract extraction with and without anterior chamber intracocular lens implantation and to evaluate the use of anterior chamber implant.

00000000000000000000000000000000

REVIEW OF LITERATURE

REVIEW OF LITERATURE

The first person who probably mentioned the possibility of lens implantation was a peripatetic ophthalmologist of the 18th century named Tadini.

In 1795 cassaneta the court eye doctor of Dresden performed cataract operation and implanted an artificial lens. The artificial lens was made of a glass and it was inserted through wound of cornea into the eye. He realised however that the glass lens could not substitute for the natural lens because during this experiment, the glass fell onto the bottom of the eye.

In 1949 at the end of cataract operation Ridley was asked by a medical student why he did not replace the sick lens with a new one. This question gave Ridley the impetus to explore the possibility of lens implantation. He designed a lens to imitate the natural lens, made of acrylic material after seeing as particles of inert material lodged in the eyes of fighter pilots injured during world war II.

The first intracocular lens was implanted by Ridley into the capsular bag following extracapsular cataract extraction at St. Thomas Hospital London on 29th November 1949 and second was implanted on 23rd August

1950, Ridley implanted approximately one thousand of his original IOLs. Many of his cases remain successful as late as 1966. By 1970 15% of his implants were removed.

Around 1959 Ridleys lens implantation were given up due to numerous postoperative complications like severe post operative reaction, iritis, occlusion of the pupil by dense inflammatory membrane, late thickening and opacification of the posterior capsule, loss of anterior chamber, hyphaema, secondary glaucoma, iris atrophy from pressure by PVA, decentring and IOL dislocation. Decentring and IOL dislocation were common. These were as a result of inadequate support and stabilisation of the fairly heavy IOLs. In 1954 Parry attempted to solve the problem of dislocation by anchoring the Ridley IOL by means of a tentakulum thread with the ends left loose beneath the conjunctiva. Ridley's lenses are described as first generation lenses.

The complications and technical difficulties associated with original Ridley posterior chamber IOL led to attempt to place the pseudophakos in the anterior chamber using the angle recess for fixation purpose. There were several major advantages of anterior chamber

fixation like implantation could be performed after either intracapsular or extracapsular cataract extraction, as secondary implantation and minimum dislocation of the IOL. These are described as second generation lenses.

Baren on 13 May 1953 was the first to implant a anterior chamber lens. It had the shape of a curved disc bent toward the cornea to such an extent that it came into contact with corneal endothelium. This introduced a problem that has been frequently encountered with many other style of anterior and iris supported IOLs, namely direct contact with the corneal endothelium leading to corneal decompensation.

The Strampalli triped anterior chamber lens was first implanted on September 28, 1953. This became the prototype of rigid type anterior chamber lens.

Danheim in 1952 designed the first flexible closed loop type of anterior chamber lens. This lens failed because the haptic were manufactured from nylon (Supramid-6). This polymer undergoes a hydrolytic biodegradation when implanted in biological tissues. This led not only to irritation within the eye but to the breakdown of the loops and actual disintegration of the IOL with dislocation.

Barraquer modified the Danheim lens and his own closed loop anterior chamber lens by cutting away one half of the closed loop in essence creating the first J-loop intracocular lens.

The first choyce rigid anterior chamber (Mark I) appeared in 1956. Numerous modification of this lens have culminated in the production of the mark VIII and mark IX IOL. Complication such as uveitis glaucoma Hyphema (UGH) syndrome of Ellingsen were initially attributed to warped foot plates and poor edge finish on some poorly made copies of choyces lens. However these problem have been corrected by improvement in manufacturing techniques. Thus various modern anterior chamber lens have been produced since 1980 (Table 1). The most popular anterior chamber lenses at present are shapard universal IOL, Parvu universal IOL, universal radial C-loop IOL, Freeman universal IOL).

In June 1955 the development of iris supported lenses began with the introduction of the Epstein 'Collar Stud' lens. This was essentially an anterior chamber lens with iris fixation. The original iris clip lens was developed by Binkhorst in 1957 and was used for the first time on August 11, 1958. Binkhorst designed his lenses based on the facts that PMMA is well tolerated, posterior chamber lenses had, had a strong tendency to dislocate,

anterior chamber lenses had a strong propensity to cause corneal complication, Ridley posterior chamber lens with posterior surface of iris did not in itself give rise in any complication. He believed that iris atrophy and its consequence were caused by uveitis and not by contact.

In effect the idea of iris fixated lenses represented an attempt to avoid major complication of posterior chamber lenses and the most important complication arising from anterior chamber lenses namely corneal touch and decompensation.

Other modification of iris supported IOLs included Binkhorst modification of his original IOL (Binkhorst 2 loop iridocapsular lens) the use of metal as a loop material, the introduction of Epstein Maltese cross lens (which evolve into the Gopland lens) introduction of Pydorev Style IOL (Sputnik iris clip lens), the Worst Medallion Irido capsular lens and Worst platinum lens. Many of the these iris supported lenses were very successful and did much popularise the concept of intra ocular lens implantation throughout the world. However various long term complications were

noticed with these IOL styles in many cases. This led to an eventual abandonment of these styles in favour of well designed modern anterior chamber and posterior chamber lenses. From 1975 to the present information from the extensive clinical experience with IOL during the past decade has contributed to a rapid and highly innovative era of IOL development of utmost importance has been the increasing use of ICCE and posterior chamber implantation. Numerous modern well designed anterior chamber IOL have been introduced. There has been continuous improvement in lens design and in IOL manufacturing techniques are far more refined and are safer. This is the era where iris supported lenses began to give way to the more modern IOL styles. This era has also seen the transition from nylon to polypropylene and PMMA as loop material.

Lens implantation intensified the interest in the corneal endothelium. New methods of examination (such as specular microscopy, pachymetry scanning electron microscopy) are constantly expanding our knowledge of the physiologic, physical and chemical properties and role of the endothelium. New ways are being sought to protect the cells by using safer material

Dr. Suresh Dabholkar

Department of Ophthalmology
University of Michigan Hospital

(different plastics, glass, silicone etc.) which are less toxic and dangerous to the endothelium than PMMA, by coating existing lenses with such substances as methyl cellulose, sodium hyaluronate (Healon), chondroitin sulfate and serum. Ultraviolet rays filtering dyes are added to the lens to protect the macula from harmful radiation.

Table 1
Evolution of intracular lenses

Generation I (1949-54) original Ridley posterior chamber

1. Ridley 1949
2. Parry (Implantation modification, 1954)

Generation II (Ca 1952-1962) Development of Anterior chamber lenses

1. Rigid or Semirigid
 - Baron 1952, 1954
 - Schaeff, 1953
 - Strampelli tripod, 1955
 - Schreck, 1954
 - Bietti, 1955
 - Choyce Mark I 1956
 - Ridley Mark I and II 1957, 1960
 - Roberg - Ans 1961
2. Flexible or Semiflexible loops
 - a. Closed loops
 - Danishim 1952
 - Strampelli 1956
 - Lieb and Guerry 1957
 - b. Open loops
 - Barraquer, J-loop 1959

Generation III (Ca 1953-1970) Continued development of anterior chamber lenses and introduction of iris-supported lenses

Anterior chamber

1. Rigid or Semirigid

choyce mark II 1957 to choyce mark VIII, 1963

2. Flexible.

iris supported

Eptein "Collar stud lens, 1953

Binkhorst iris clip 1957, 1958

Eptein maltese cross (Evolved into epteland-Binkhorst lens) 1962

Fyodorov type I iris clip 1964

Binkhorst iridocapsular 1965

Fyodorov V-type II Sputnik iris clip 1968

Werst Medallion iridocapsular, early 1970s

Werst Platina early 1970s

Generation IV (Ca 1975 to present) - Major improvement in microsurgical techniques, lens designs and lens materials introduction of posterior chamber lens.

Anterior chamber lenses

1. Rigid or semirigid

Azar Mark II 1977

Tennant Anchor 1974

2. Flexible or semiflexible loops or foot plates

a. closed loops

Ileiske 1978

Hessburg 1981

Optiflex 1981

Azar 91Z 1982

Stable flex 1983

b. Open loops or footplates

Kelman II 3-point fixation 1978

Kelman Quadriflex 1981

Kelman caniflex 1981

Kelman Multiflex 1982

c. Radial loops
Copeland 1982

Posterior chamber lenses

Pearce rigid tripod 1975

Shearing J-loop mid to late 1970 early 1980s

Sincoo C-loop, mid to late 1970s early 1980s

Sinsky, modified J-loop mid to late 1970s early 1980s

Kratz modified J-loop mid to late 1970s early 1980s

Clayman modified J-loop mid to late 1970s early 1980s

Burria, 1 open, 1 closed loop, modified J-loop
closed modified J-loop both loops closed e.g. Sheets,
Galand, Knolle

Osher - Fenkl modified J-loop with loopholes at
tips of superior loop

Ridged lenses for YAG laser capsulotomy e.g. Hoffer
ridge

IOLs with UVR absorber in optics

- IOLs with biconvex or aspherical optics

- Lynell glass optic

- Monzecco silicone (elastic) IOL

- Universal type (designed to be placed either
anterior or posterior chamber (early 1980s)

- Shepard Universal (radial loops)

- Fenster, Dualens

- Pannu type III

Generation V Improvement in material and design of
anterior and posterior chamber lenses
and introduction of visco elastic substance
in ophthalmic surgery.

ANTERIOR CHAMBER ANGLES FIXATED

LENSES IN PAST



BARON



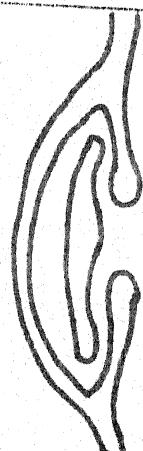

BARON



SCHARF



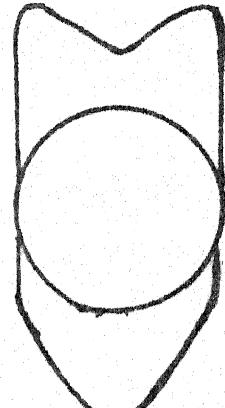

STRAMPELLI



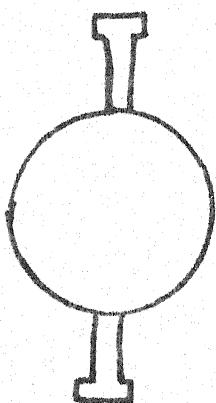

SCHRECK



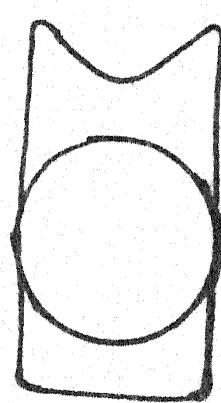

BIETTI



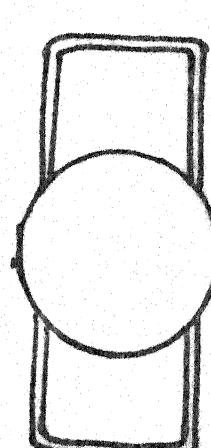

DANNHEIM



LIEB & GUERRY



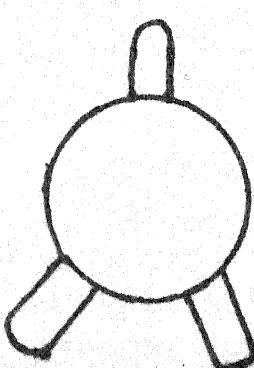

LEY MARK-I



BARRAQUER



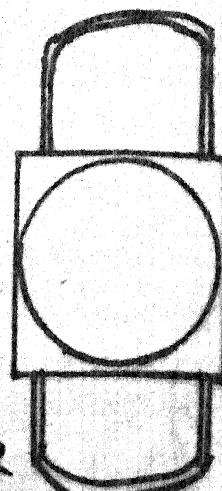

BARRAQUER

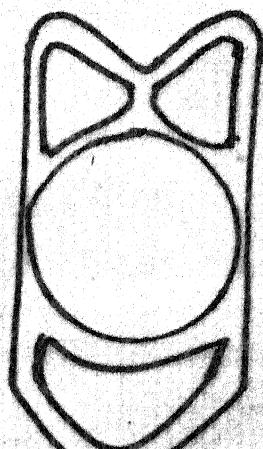

BOBERG-ANS

CHOYCE MARK-I

MODERN ANTERIOR CHAMBER ANGLE FIXATED
INTRA OCULAR LENSES



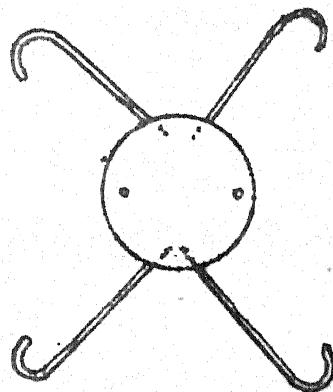

SHEPARD UNIVERSAL
IOL



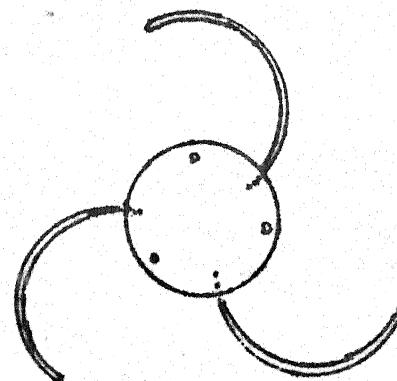

DUBROFF AC IOL



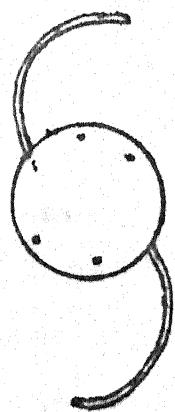

MARK IV



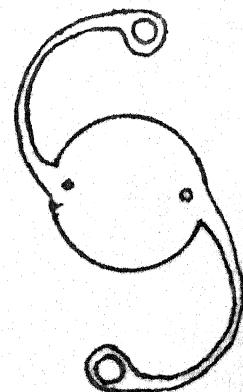

PANNU LENS



SOFT-S-LENS



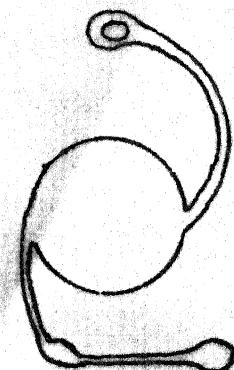

KELMAN FLEXIBLE IOL

COMPLICATIONS DURING CATARACT EXTRACTION WITHOUT LENS IMPLANT

The occurrence of vitreous loss has been shown by J. Watts (1979-1983) in 3 cases out of 181 patients. Ghelam A. Payman cited the incidence 2.4%. The figure of OCTET (1984) was 2 out of 56 cases. P.N. Nagpal et al (1985) reported vitreous loss in 12 cases out of 200 cases. J.P. Acheson et al (1988) reported 5% of 39 eyes and 3% of 50 eyes. Arun Mathur et al (1984) reported 5.25% incidence of vitreous loss.

The incidence of unplanned extracapsular extraction has been reported to be 4% (Ghelam A Payman) OCTET (1984) reported in 2 cases out of 56 cases. P.N. Nagpal et al (1987) encountered in 5 (out of 200) J.P. Acheson et al (1988) in 4(10%) of 50 eyes, and 4.47% was reported by Arun Mathur et al (1984).

The incidence of hyphaema encountered by Oxford cataract treatment and evaluation team (OCTET) (1984) was 4 out of 56 cases, in another study it was 2 out of 42 patients. OCTET (1984) encountered torn iris in one case out of 56 cases.

Expulsive haemorrhage is one of the most dramatic and serious complication of cataract surgery. Fortunately

it occurs in only 0.1 to 0.2% of all cataract extraction (Gholam A, Payman, Duke elder).

POST OPERATIVE COMPLICATIONS WITH SIMPLE CATARACT EXTRACTION

J. Watts (1979-1983) reported complication rate 4% in a series of 151 eyes in simple cataract extraction (ICCR).

Striate Keratitis was reported 23% (R.K. Mishra et al 1985) he also reported filamentary Keratitis in 6% cases (Mild to moderate).

The incidence of flat anterior chamber has been reported in 4% cases (Gholam A Payman) during early postoperative period which is caused either by wound leakage or pupillary block or combination of two. In OCTET study (BJO 1984) of 353 eyes it occurred in one eye. Laxman Rao Y et al (1980) encountered in 7.9% cases in a study group of 145 patients. There was one case of flat anterior chamber with secondary glaucoma in the study of 50 eyes (B.T. Mackati et al 1982). I.M. Muddappa et al (1985) reported 5.3% and 2.7% in two different study groups. The incidence was 12.2% as reported by H.K. Singh et al 1981. Arun Rathur et al found leaking wound in 0.57% cases. The incidence of hyphema has been reported in 7 cases by OCTET study (BJO 1984) in the study group of 353 eyes, J.F. Acheson et al (1988)

reported persistent hyphema in 2 cases out of 89 eyes, in a study group of I.N. Muddappa et al it was reported 2.7%, Arun Mathur et al encountered in 1.11%, and it was 6% in the study group of P.N. Nagpal et al (1983), he also reported intra vitral haemorrhage in 1%.

Conjunctival bleb was reported in 3 cases out of 333 eyes (OCTR 1984), in 4.2% out of 645 cases (Laxman Rao Y. et al 1980), in 4 cases of out of 100 patients as reported by P.N. Nagpal et al (1983).

Corneal oedema was reported in one case out of 333 eyes (OCTR 1984), in 9% cases out of 89 eyes (J.F. Acheson et al 1982), in 1% of the 500000 cataract extraction (Gholam A. Peyman). Endothelial corneal dystrophy was reported in 2 cases out of 150 cases as late complication (Baljit Singh 1981), J. Watts (1979-1983) reported corneal decompensation in 2 cases out of 181 eyes as a late complication. In the study by OCTR (1984) the occurrence of Uveitis was found in 2 cases (severe) out of 333 eyes. R.K. Mishra et al (1985) reported incidence of iridocyclitis in 12% cases (mild), 10% (moderate) and 1.6% (severe) and vitritis 2.2%. Baljit Singh 1981 encountered in 3-4% cases in early post operative period and 2 cases of iritis and 2 cases vitritis out of 150 cases in the late

post operative period. In the study of Arun Mathur et al the incidence of iridocyclitis remained 8.93% whereas P.N. Nagpal et al (1983) reported in 6% cases.

Endophthalmitis was reported by OCTET (1984) in one eye (of 333 eyes), 0.1%-0.6% (editorial BJG 1989), 0.20% (Arun Mathur et al) and P.N. Nagpal et al (1983) reported in 1% case.

Choroidal detachment was encountered in one case (OCTET study 1984) of 333 eyes, Daljit Singh (1981) noticed in 2 cases (of 150 cases), Arun Mathur et al found in 0.67%, Gholem A. Peyman reported in 5-8%, and in one case out of 50 cases by R.T. Maskati et al (1982).

Raised intra ocular pressure was reported in 18 eyes (of 333 eyes) by OCTET study (1984), J.P. Acheson et al (1982) encountered in 13% and 28% cases in two different study groups, R.T. Maskati et al (1982) reported secondary glaucoma in one case (associated with shallow anterior chamber) out of 50 eyes, 2% was reported by Gholem A. Peyman.

The OCTET study (1984) of 333 eyes reported iris in the wound in one case, vitreous to section in 3 cases, episcleritis in 2 cases, displaced pupil in one case,

hypopyon in 2 cases and vein occlusion in one case.

R.K. Mishra et al (1985) found average duration of inflammation in the eye for 1-2 weeks.

J.F. Acheson et al (1988) noticed lens capsule remnant in 1% case and haemorrhagic vitreitis in 5% cases B.T. Maskati et al (1992) reported vitreous face in the anterior chamber in 16 cases (of 50 cases) at 6 week period. Vitreous touch syndrome was reported in 2% cases (P.N. Nagpal et al 1985).

The incidence of cystoid macular edema (CME) has been reported in 3% cases by J.F. Acheson et al (1988) out of 89 cases, 40-50% at 6 weeks by fluorescein angiography method (Gholam A., Poynen) 15 to 47% fluorescein angiography method (Alpar, Fischner), Jaff et al (1991) figured in 8.5% cases. J. Watts (1979-85) did not encountered any case of CME among 181 cases. The incidence of CME was 2% in the study group of P.N. Nagpal et al (1985), R.K. Mishra et al (1985) reported in 2% cases.

The incidence of retinal detachment has been reported 2.9% in aphakic eyes and occurrence of such cases was 50% in first year (V.E. Benson), 2% incidence was reported by Duke Elder, J. Watts (1979-1985) encountered in 2 cases in the study group of 181 eyes.

Jaff et al (1981) reported 1.5%, in OCTET (1984) study of 553 eyes retinal detachment occurred in 1 case, J.F. Acheson et al (1988) found in 2% cases, and 2.2% (Gholam A. Peyman), P.N. Nagpal et al (1989) encountered in 2% cases.

The incidence of epithelial ingrowth has been reported in 0.1% of all cataract cases (Gholam A. Peyman). Implantation cyst in anterior chamber after cataract surgery was reported in 3 cases (Laxmi Narayan et al 1983) at 6 months to 2 years period. Occurrence of ptosis (2mm) following cataract surgery has been reported in 6.2% (N.I. Price et al 1989) which persist for 6 months. Kaplan et al (1980) reported in 15.5% following local anaesthetic infiltration.

The visual acuity results given by J. Watts (1984) after aphakic correction were 6/12 or better achieved by 83% cases and less than 6/12 were achieved by 17% cases. In the study group of 200 cases P.N. Nagpal et al (1989) the visual acuity results were 6/6 achieved by 42 eyes, 6/9 by 55 eyes, 6/12 by 49 eyes, 6/18 by 18, 4/24 by 14, 6/36 by 9, 6/60 by 4, less than 6/60 8 eyes, complete loss occurred in one case.

Arun Nathur et al (1983) reported the visual results of 150 cases 6/6 (45.71%), 6/9 (21.28%) 6/12(3.19%) 6/24 (5.31%), 6/36 (3.19%) 6/60 (2.12%) 1/6-5/60 (0.6%). The causes of low vision were macular degeneration (2%), Myopic degenerative 6%, central retinal vein occlusion 1%.

In the study group of OCTET (1984) out of 116 cases the visual acuity were 6/5 achieved by 30 cases, 6/60 by 40 cases, 6/9 by 29 cases, 6/12 by 10 cases, 6/18 by 2 cases, 6/24 by 2 cases, 6/36 was achieved by one case, 6/60 by 1 and CF by 1.

OPERATIVE COMPLICATIONS IN CATARACT EXTRACTION WITH IOL

Orbital haemorrhage is a major complication of retrobulbar injection. Nikhil C. Kaushik (1981-1983) encountered in 26 cases out of 3453 patients Subhash P. Kadam (1987) saw in 6 cases out of 146 patients. All cases with retrobulbar haemorrhage were postponed for operation.

With the modern microsurgical techniques vitreous loss is estimated to occur in 2 to 4% (Gholam A. Peyman). In a study of 100 cases Vilas Bidaye (1988) reported vitreous loss in 2% cases, other authors like R.K. Mishra

et al. (1986) reported in 2 cases in a series of 185 patients, J. Watts (1979-1983) reported in 1 case out of 44 patients. In a series of 53 (eyes) it was reported to be 26% (Arch ophthalmol 1987). Vitreous loss follows lens extraction when the vitreous is either pushed out of the eye by external pressure on the globe or pulled out by vitreous attachment to the lens. It is postulated that a subclinical subchoroidal haemorrhage or serous choroidal effusion could also cause unexplained vitreous prolapse (Gholam A., Payman).

S. Bharti et al (1984-85) in a study of 100 cases described disturbances of vitreous face. If vitreous remains in the anterior chamber with treatment the implantation should be abandoned.

INTRA OPERATIVE SWALLOWING OF ANTERIOR CHAMBER

Prolapsing iris and bulging of vitreous causes shallowing of anterior chamber during operation. N.C. Nabata (1989) in a study of 20 cases reported vitreous bulge in 2 cases, bulging of iris-lens diaphragm in 2 cases. Subhash P. Kadam (1987) reported, high vitreous pressure in 4 patient in the study of 146 cases and described that if vitreous pressure (Positive vitreous pressure) is high, no implantation should be carried out. In shallow anterior chamber, it is difficult to retain the anterior chamber with air. Air usually escapes when the lens is

being inserted. Tucking of iris commonly occur. With the use of visilon these complications are nil (S. Tony Fernandez 1989). Hyphema: It is common complication during intracocular surgery. It is usually not significant and stops spontaneously (S. Bharti et al 1984-1986). The source of bleeding may be from iris and schlemm's canal (Subhash P. Kadam 1987). He reported hyphema in 18 cases out of total 146 patients. In another study it was encountered in 2% cases (AJO 1989).

Incarcation of haptic into wound and iris: on occasion especially during learning phase of the surgery one or very rarely two feet of haptic of an anterior chamber angle fixed lens may not be placed properly under the scleral edge but left in the wound (Fechner) S. Bharti et al (1984-1986), in a study of 100 cases described about difficulty in introduction of the IOL, tucking of the iris with the haptic and breaking the foot of the intracocular lens during implantation in the anterior chamber. Lens loop may be engaged in the iris if pupil is kept dilated during implantation (Subhash P. Kadam 1987).

As seen in the study group of 20 cases of Dr. Bharti (1986), 10 cases developed complications like 15% of the eyes developed pupillary block syndrome (Kadam, 1987)

POST OPERATIVE COMPLICATIONS IN CATARACT EXTRACTION WITH IOL IMPLANTATION IN ANTERIOR CHAMBER

A mild degree of corneal edema with folds in descemet's membrane is commonly seen post operatively. It indicates the extent of operative trauma to the corneal endothelium (Pechner). The incidence of Striate Keratitis (mild to moderate) has been reported 70% (R.K. Mishra et al 1985) in a series of 183 patients, Daljit Singh et al (1984) encountered in 18.1% (with visilon) 12% (IOL without visilon) in an experimental study on rabbit. O.P. Billora, et al (1986) reported in 29.5% (with rigid anterior chamber IOL) and 19.82% (Flexible IOL) in the study of 500 patients. It was 2% incidence in the study of Vilas Bidaye (1988) in 100 cases of intraocular lens implantations. Various other authors reported incidence of striate keratopathy in different series of studies like 8 cases in a study of 146 cases (Subhash P. Nadum, 1987), in 4 cases (without visilon) and 6 cases (with visilon) in series of 60 IOL implants (S. Tony Fernandes et al 1986). Slight in 19.6% and moderate in 9.8% cases out of 100 cases (Daljit Singh et al 1985) in 2 cases in a study group of 12 patients (M.S. Raju 1985) and in 15 cases in the study group of 20 cases of R.C. Nahata (1985), he also reported corneal edema in 15 eyes in the same study group. Post operative iridocyclitis may

occur due to infection or may be related to surgical manipulation or occurring as a response to transient breakdown of blood aqueous barrier. The incidence of iridocyclitis was reported by R.K. Mishra et al (1985) to be mild 22%, moderate 6% and severe 11% in a study group of 185 patients. In the same series the incidence of vitritis was 4-5% and endophthalmitis nil. In a study group of 500 IOL implantation O.P. Billare et al (1986) encountered uveitis in 14.7% (Rigid anterior chamber IOL) and 9.8% (flexible IOL) and 2% was found in a study group of Vilas Bidaye (1988). In the study group of 146 cases, Subhash P. Kadam noticed iritis in 17 cases (mild) 6 cases moderate and severe in one case.

H.C. Nehata (1985) reported in 4 eyes (of 20 eyes). In S. Tony Fernandez et al's study group of 60 patients mild iritis occurred in 2 (done without visilon) and 4 (where visilon was used). In another series of 100 cases. Baljit Singh et al (1985) studied in 11.5% cases severe uveitis was reported in 0.9% (R.K. Mishra 1985), persistent iritis 0.4-1.2% (F.D.A. study). 3 patients out of 7 patients (Baljit Singh 1980), N.S. Raju (1985) reported persistent uveitis in 0-66% cases. Infectious endophthalmitis is a potentially devastating complication of any surgical

procedure including IOL implantation most studies have found that infectious endophthalmitis does not occur with high frequency following IOL implantation than one could anticipate following simple cataract removal. Two major epidemic occurred in 1975 and 1976 (Apple D.J. et al 1984, Fechner, Alpar). The cause of infectious endophthalmitis was contamination of neutralising solution (Sodium bicarbonate). In 1975 13 patient developed fungal endophthalmitis following IOL implantation. In 1976 6 patient developed *Pseudomonas aerogenes* endophthalmitis. The incidence of toxic lens syndrome (Sterile endophthalmitis) has been reported to be 7% by ^{dry} pack method and 1.5% wet pack method of sterilization (Apple D.S. et al 1984, Alpar 1982). In a study group of 145 patients Subhash P. Kadam (1987) reported endophthalmitis in one case 4th month after operation. In the study group to 158 cases S. Bharti et al (1985) also encountered iritis and endophthalmitis. There was no incidence of endophthalmitis or any kind of infection in study group 185 patients (R.K. Mishra et al 1985) and 25 patients of Y.M. Paranjpe (1983) study.

A shallow or flat anterior is an absolute emergency in the eyes that have anterior chamber IOL. Since the contact between IOL and corneal endothelium is extremely

damaging to the cornea. The majority of such cases result from wound leak (Fechner). Daljit Singh et al (1985) reported the incidence 1.6% in a case study of 100 patients. In a study of 158 patients S. Bharti et al (1984-1984) also encountered similar incidence.

Tucking of iris (entrapped fold of peripheral iris tissue) in the angle by haptic, usually occur during insertion, if IOL is angled too posteriorly. An oval pupil with vertical axis parallel to the axis of the IOL is characteristic, but this may not be readily apparent when the pupil is partially dilated at the time of surgery. R.K. Mishra et al (1985) reported in the study group of 185 patient the incidence of iris tuck and distorted pupil in 15% cases, riding of pupillary margin over the lens in 2% cases, upper loop engaging in iridectomy in 2% cases, axial rotation of the lens in 5% cases, adhesion between the lens and iris in 4% cases, anterior dislocation and superior loop slipping out in 0.3%, air behind the implant in 1.6% cases, precipitate deposition on the IOL with no uveitis in 7% cases. Mild distortion of the pupil was found in 3%, moderate in 4.9% and marked 2%. Iris atrophy at the contact with IOL was in 10.9% (mild), 1.6% (Moderate) and 2.1 (Severe). In a study group of 500 patients O.P. Billare et al

(1986) reported iris tuck in 22.02% (Rigid IOL) and 8.19% (flexible IOL), pupillary distortion in 28.16% (Rigid IOL) and 8.13% (flexible IOL), lens matter in pupil 9.68% (Rigid IOL) and 1.16% (flexible IOL), Pigment dispersion in 24.22% (Rigid IOL) and 13.11% (flexible IOL). Vilas Riddye (1988) reported opacification of lens in 1% in a study of glass lenses in 100 patients. Subhash P. Kadam (1987) reported in his study group of 146 cases the incidence of iris tuck in 6 cases and internal iris prolapse 4 cases. The tremulousness of the implant occurred in 2 cases. Ciliary tenderness was found in 2 cases.

In a study group of 220 cases R.K. Mishra et al (1989) in 5 years study period revealed iris atrophy in 60%, pupillary capture 4.5%, tilt or rotation of IOL in 8.1%, irregular anterior chamber depth in 2.2% liberation of pigment in 30%, E.P.'s 2.2%. In 25 IOL implanted cases Y.M. Paranjpe (1983) found iris pigment deposits on IOL surface and anterior vitaceous face on 3rd day which reduced after 15 days of operation. H.S. Raju (1985) did not find pigment deposits on the IOL in a study group of 42 patients. There was no incidence of dislocation. The circumciliary flush of low grade persisted in 6 cases (50%) for 2-3 weeks. The incidence of iris tuck, dislocation, iris atrophy was nil in a study group of Daljit Singh (1980), J. Watts

(1979-1983) did not encounter iris tuck, pupil block and iris prolapse in the study of 44 patients implanted with intracocular lens in the anterior chamber.

Jonathan N. Frantz (1988) reported 3 cases with 35 JM anterior chamber IOL had pain photophobia, diminished vision. There was pigment with flare seen in the anterior and posterior surface of the optic of the IOL which had bowed backward touching the anterior iris stroma.

Hyphema is fairly common but usually innocuous complication most frequently occurs between the second and seventh post operative days. It is caused by bleeding from small vessels crossing the wound. Minor trauma may precipitate hyphema in some cases. In a study group of 146 cases subhash P. Nadam (1987) saw hyphema in 3 cases which was well controlled in 4 days. In S. Tony Fernandez, et al's study of 60 IOL implants hyphema occurred in 1 case (IOL used without visilens) and 2 cases (IOL used with visilens), Daljit Singh et al (1985) reported 6.5%. It was 12% in the study group with IOL A.B. Azar 912 anterior chamber IOLs (Arch Ophthalmol 1987).

The cornea can decompensate if large amount of endothelial cells are lost depending on surgical technique and type of IOL used, the implantation of IOL following cataract extraction may be more harmful to corneal endothelium than simple cataract extraction(Alpar and Fechner). Average endothelial cell loss following routine intra capsular cataract extract extraction has been shown to vary between 5% and 12% (Jaffe et al), Worst et al (1984) documented that even momentary contact between PMMA and endothelium caused 20 to 30% cell loss in rabbit and human corneas. In Jaffe's series 35 to 40% endothelial cell occurred in IOL cases (Forstot et al 1977). In Gould's (1980) series the average cell loss was 50% compared with the about 10% of Knight (1978) and in the cases of Sugar et al (1986) 35.2%. The influence of the endothelial microscope is evident from the statistics that involve eyes operated on after 1976. Hirsh et al (1977) found an average of 14% endothelial cell loss in cataract with implant versus 13% in cataract without implant. Dren and Waltman (1978) reported 11.6% after uncomplicated cataract extraction versus 4.1% after cataract operation without lens implantation. In complicated lens implantation, especially with presentation of vitreous the cell loss increased to 55-5% (Kraff et al 1978). It is found that

there is a close relationship between cell loss and degree of surgical trauma (John J. Alpar, Paul U. Fechner 1986) Little (1979) described that on 3rd post operative day in a clear cornea without descemet fold, cell loss was 0-10%, in clear cornea with descemet membrane folds cell loss was 10-20% in striate keratitis cell loss was 15-35%, in the area of cornea with firm epithelial oedema cell loss occurred 35-60%. In area of cornea with bullous epithelial oedema cell loss occur 50-70%, in cloudy cornea cell loss was more than 70% (John J. Alpar, Paul U. Fechner 1986). In FDA study the incidence of corneal endothelial dystrophy (Pseudophakic bullous Keratopathy has been reported to be 1.2% in a year follow up (Apple D.J. et al 1984).

R.K. Mishra et al (1985) reported corneal dystrophy 1% in a series of 185 cases. G.P. Billere et al (1986) reported corneal oedema in 7.9% (Rigid type Anterior chamber IOL implanted cases) and 16.72% (Flexible anterior chamber IOL implants), corneal decompensation 2.7% (Rigid anterior chamber IOL) 11.47% (Flexible anterior chamber IOL) in a series of 500 patients. Diljit Singh (1980) reported endothelial corneal degeneration in 2 cases in a series of 7 cases of IOL implants. In the study group of N.C. Mahata persistent corneal oedema occurred

in 3 eyes out of 20 eyes.

Jonathan H. Prentz (1988) reported endothelial cell loss 28.5% in 3-6 months period. In study of IOL A.B. Azar 912 anterior chamber intracocular lens the incidence of corneal oedema was 12%. In surgidev style leiske A.C. IOL study Pseudophakicbullosus Keratopathy has been described as a late complication on long term study (Arch ophthalm 1987). In a study of 44 patients J. Watts (1979-1983) did not come across any such case of corneal decompensation.

Rise in intracocular pressure (above 20.6 mm Hg schiotz) has been reported in 7% cases on 7th day after operation, 1.6% on 15th day and 0.54% on 45th day in a study of 189 cases, (R.K. Mishra et al 1985). J. watts (1979-1983) reported in 2 cases out of 44 cases of anterior chamber IOL implant. Daljeet Singh et al (1984) reported glaucoma in 8.33% in a experimental study group in rabbits. In a study of 500 patients O.P. Billere et al (1984) found 7.92% incidence (Rigid anterior chamber IOL implants) and 1.6% (Flexible loop anterior chamber IOL implant), 2% incidence was revealed by V.K. Bidwai (1985). S. Bharti et al (1984-1986) also encountered acute glaucoma in a study group 156 cases. Subhash P. Kadam (1987) noticed 4 cases of 146 patients study. R.K. Mishra et al (1989) found in 3.1% cases.

In a study of 53 patients implanted with IOL A.B. Azar 912 AL IOL the incidence of glaucoma was 13%. In surgical style leiske AC IOL, implantation secondary glaucoma has been described as late complication on long term study (Arch Ophth. 1987).

Cystoid macular edema (Irvine Gass syndrome) is more frequent following intracapsular extraction (particularly when associated with vitreous loss) than uncomplicated extracapsular extraction. Prostaglandin have been implicated as direct mediator of the noxious stimulus.

In J. Watts (1979-1983) study of 44 anterior chamber IOL implanted cases CME occurred in 1 case. In a study of 53 eyes implanted with semiflexible close loop IOL (IOL AB Azar 91X ACIOL) the incidence was 13%, in surgical style leiske AC IOL, 3.2% (Arch Ophth 1987). R.K. Mishra et al (1985) reported 15.8% CME appeared on 7th day in 1.6% cases, on 15th day in 2.2% cases and on 30th day in 10% cases. CME disappeared in 2 months in 14%, in 3 months in 7.8% cases and in 1.6% cases it remained unresolved in 6 months. In series of 193 cases CME was experienced in 6 cases (Subhash P. Kadam 1987). The incidence of macular

oedema has been documented highest in anterior chamber intracocular lens implantation, 665 out of 27919 (Recent advances in Ophthalmology by Davidson 1986), Daljit Singh 1982 delineated incidence of clinical CME in 2-3% cases and 40-50% cases angiographically. The incidence remain 10% in a study group of R.K. Mishra et al (1989). S. Bharti et al also mentioned occurrence of CME while studying 153 cases of IOL implants in the anterior chamber, N.C. Bhata (1983) reported in one eye out of 20 eyes N.S. Raju (1985), in a study group of 12 patients and S. Tony Fernandez et al (1986) in study group of 60 cases did not encounter any case with CME.

The frequency of Retinal detachment is about the same for pseudophakic and aphakic eyes provided no vitreous loss occurred during surgery and if it did, a proper vitreous toilet was performed (Alpar, Fechner 1986). S. Tony Fernandez et al 1986) reported retinal detachment in one case out of 60 IOL implanted cases. In various studies by different authors (J. Watts, Jonathan M. Frantz, Daljit Singh, R.K. Mishra, G.P. Billare, Subhash P. Nadam, S. Bharti) no such incidence of retinal detachment was encountered.

In the study group of 60 IOL implants 20 patient complained of disturbance in looking at light, 2 cases complained of moving shiny objects in front of the eye 3 cases had tenderness. IOL with intracapsular extraction gave good results as compared to extracapsular extraction. It was concluded that for Indian condition intracapsular extraction with anterior chamber flexible lenses are ideal (S. Tony Fernandez et al 1996).

In the study group (60 IOLs) of S. Tony Fernandez (1996) the visual results achieved after correction or without correction were 6/12 to 6/12 by 70% cases 6/18 to 6/36 by 26.2%. Causes of low vision were macular changes in 8 eyes, corneal opacity in 4 eyes. No reason was found in 4 cases. 4 eyes did not require correction for distant vision, 14 eyes required sphere but no cylinder, 18 eyes required cylinder upto +4D and 2 eyes required above 4D cylinder.

R.K. Mishra et al (1997) revealed that 6/6-6/9 vision was attained by 35% cases, 6/12-6/18 obtained by 46%, 6/24 achieved by 14.6% and 6/60 by 6.5% cases. Binocular vision was very good in 48% cases, good in 39%, satisfactory in 9% and poor in 12%. As far as patients satisfaction was concerned 49% (very good) 30% good, 14.5% satisfactory and 6.5% poor.

In the study groups of O.P. Billere (1986) the visual results were 6/12-6/6 in 78% (group I) and 76% (group II), 6/36-6/18 could achieved by 15% (group I) and 17% (group II), CF - 6/60 achieved by 7% each group.

Vilas Bidaye (1988) reported that 6/6-6/12 was achieved by 64%, 6/12-6/24 by 28%, 6/24-6/60 by 7% and 6/60 by 01%.

The visual results in the study group (158 eyes) of S. Bharti et al (1985) were 6/6 by 36-70%, 6/9 by 47.46%, 6/12-6/18 by 12%, 6/24-6/36 by 3% and 4/60 saw by 0.63% cases.

V.N. Paranjpe (1983) concluded the results of visual acuity in 25 IOL cases were 6/6 by 4 eyes and 6/12 saw by 21 eyes.

In the study group of N.C. Mahata (1985) the results of 20 IOL cases were 6/12 or better saw by 9(60%) 6/18 saw by 4(26.7%) and 6/60 by 2 eyes (12.5%).

J. Watts's (1984) report of visual acuity among the 181 cases, were 6/12 or better achieved in 92% and less than 6/12 was achieved in 8% cases.

MATERIAL AND METHODS

MATERIAL AND METHOD

The cataract patients attending Out Patient Department of Ophthalmology M.L.R. Medical College, Jhanai were admitted in the hospital. They were divided into two groups. In twenty five patients (i.e. 25 eyes) simple cataract extraction was done without IOL implant and in another twenty five cases the cataract extraction associated with IOL implantation in the anterior chamber was done.

A thorough preoperative evaluation, general, systemic and local examination and routine investigation were carried out, as per proforma attached.

The patient selected for intra ocular implantation were mainly senile cataract willing for IOL implantation and unilateral cataract.

A thorough examination was done with special emphasis on hypertension, diabetes mellitus, enlarged prostate, asthma, nervous patient, thyroid disease, emphysema, cerebrovascular insufficiency.

The patient with uniecular eye, complicated cataract, diabetic retinopathy, history of retinal detachment, endothelial corneal dystrophy, iris atrophy keratitis with corneal opacity, chronic glaucoma not controlled with medical treatment and high myopia were excluded from the present study. The patients having vitreous prolapse or vitreous loss during surgery were also excluded from present study.

The patients undergoing for IOL implantation, their refractory condition was determined preoperatively and implant of appropriate power was placed in anterior chamber.

PRIARY REFRACTORY METHOD

A detailed past history regarding refractory condition of the patient was taken. If he was using any glasses and its power was recorded.

The power of the intracocular lens to be implanted was calculated by the formula:

$$18 + (\text{PRE} \times 1.25)$$

(PRE = Primary refractory error)

RETINOSCOPY

In this method retinoscopy was carried out at the time of operation. After extraction of cataract visilon was injected into the anterior chamber. Thereafter retinoscopy was performed by an assistant and thus refractory condition of the patient was determined.

Selection of Intracocular lens

We had three types of 'flexible open loop angle fixated anterior chamber lenses'.

Shepard universal IOL, Dubreiff type (radial - C AC universal IOL) and J-Loop IOL (Shah and Shah)

PREOPERATIVE PREPARATION

Night before the operation, patient was kept under light sedation with tab. Diazepam 5 mg., acetazolamide 500 mg. and antibiotic drops (Chloromycetin).

Dilatation of pupil was done with drosyn eye drops 10% started two hour prior to operation.

Tab. Diamox 500 mg. was given two hour prior to operation.

Injection Mannitol 20% (0.5/kg weight) I/V started 20 minute before the operation (in cases selected for IOL implants).

Anaesthesia : Topical instillation of Lignocain 4%,
Facial block and retrobulbar injection with
lignocain 2% along with 1:1000,00 epinephrine.

Operation : After dropping the part, lid sutures were passed in upper and lower lid, suture passed in superior rectus muscle and fixed. A limbus based conjunctival was made and vessels cauterised. A section was made from 9.0° clock to 3.0° clock position and preplaced suture passed at 12.0° clock position. One peripheral iridectomy was made. Intracapsular cataract extraction was performed with cryomethod. The cases which had accidental extracapsular extraction were not included in the present study.

Viailon was introduced into the anterior chamber followed by implantation of the intraocular lens in the anterior chamber.

The section was closed with 5 to 7 corneoscleral sutures with 8-0 monofilament.

The operative complications were observed and noted on the proforma.

Post Operative Care

All patients were kept under tab. Septran 2 BD, Tab. Brufen 400 mg 1 DDS, Tab. B complex and daily dressing for seven days of the post operative period.

The patients were discharged from the hospital 7 days after the operation. During their hospital stay day to day observation was done and noted.

The follow up was carried out initially after 7 days of discharge when stitches were removed. Thereafter every 15 days till 6 weeks followed by monthly check up in the Out-Patient Department for 6-10 months.

The examination were carried out as per preform, with the help of diffuse illumination, oblique illumination, slit lamp, gonioscopy, indirect, direct ophthalmoscopy, retinoscopy and visual acuity was noted. Tryglasses and tonometry was done in relevant cases.

0000000000000000

O B S E R V A T I O N

OBSERVATION

The present study has been undertaken in fifty patients of cataract admitted in the hospital of N.L.B. Medical College, Jhanai. They were divided into two groups, Group A and group B. Each group consisted of 25 patients.

Group A: All cases were subjected for intracapsular cataract extraction.

Group B: Intracular lens implantation were done in the anterior chamber after intracapsular cataract extraction.

The study was carried out from operative period to post operative follow up for 6-10 months commencing from August 1988 to July 1989. The average period of follow up was 7 months.

The diagnosis of cataracts have been shown in table 1, 2.

Table 1.
Different Types of Cataract.

| Diagnosis | Group A No. | Group A % | Group B No. | Group B % |
|--------------------|----------------|--------------|----------------|--------------|
| Mature Cataract | 19 | 76 | 15 | 60 |
| Immature Cataract | 6 | 24 | 7 | 28 |
| Traumatic Cataract | - | - | 3 | 12 |
| Total | 25 | 100 | 25 | 100 |

There were 19 cases of senile mature cataract in group A and 15 cases in group B. The number of immature cataracts were 6 in group A and 7 in group B. Three cases of traumatic cataract were also included in group B. Condition of the other eye has been shown in Table 2.

Table 2
Condition of the other eye.

| Diagnosis | Group A No. | Group A % | Group B No. | Group B % |
|-------------------|----------------|--------------|----------------|--------------|
| Aphakia | 4 | 16 | - | - |
| Immature Cataract | 6 | 24 | 3 | 12 |
| Normal | 15 | 60 | 22 | 88 |
| Total | 25 | 100 | 25 | 100 |

In group A there were 4 cases with aphakia and 6 cases with immature cataract in the other eyes where as in group B only 3 cases had immature cataract in the other eyes.

The age and sex distribution of the selected cases has been shown in table 3.

Table 3
Age-Sex Distribution of the patients

| Age group | GROUP A(Without IOL) | | | | | | GROUP B(Wth. IOL) | | | | | |
|-----------|----------------------|----|--------------------|----|-------------------|-----|-------------------|----|--------------------|---|-------------------|-----|
| | Male No. % | | Female No. % | | Total No. % | | Male No. % | | Female No. % | | Total No. % | |
| 10-20 | - | - | - | - | - | - | 1 | 4 | - | - | 1 | 4 |
| 21-30 | - | - | - | - | - | - | 1 | 4 | - | - | 1 | 4 |
| 31-40 | - | - | - | - | - | - | 1 | 4 | - | - | 1 | 4 |
| 41-50 | 2 | 8 | 1 | 4 | 3 | 12 | 2 | 8 | - | - | 2 | 8 |
| 51-60 | 6 | 24 | 2 | 8 | 8 | 32 | 7 | 28 | 1 | 4 | 8 | 32 |
| 61-70 | 7 | 28 | 4 | 16 | 11 | 44 | 9 | 36 | 1 | 4 | 10 | 40 |
| 71-80 | 1 | 4 | 2 | 8 | 3 | 12 | 2 | 8 | - | - | 2 | 8 |
| Total | 16 | 64 | 9 | 36 | 25 | 100 | 23 | 92 | 2 | 8 | 25 | 100 |

The youngest patient in the study group A (Simple cataract extraction) was 45 year old and the oldest was 72 years. The average age was 64 year. There were 9 females and 16 males in group A.



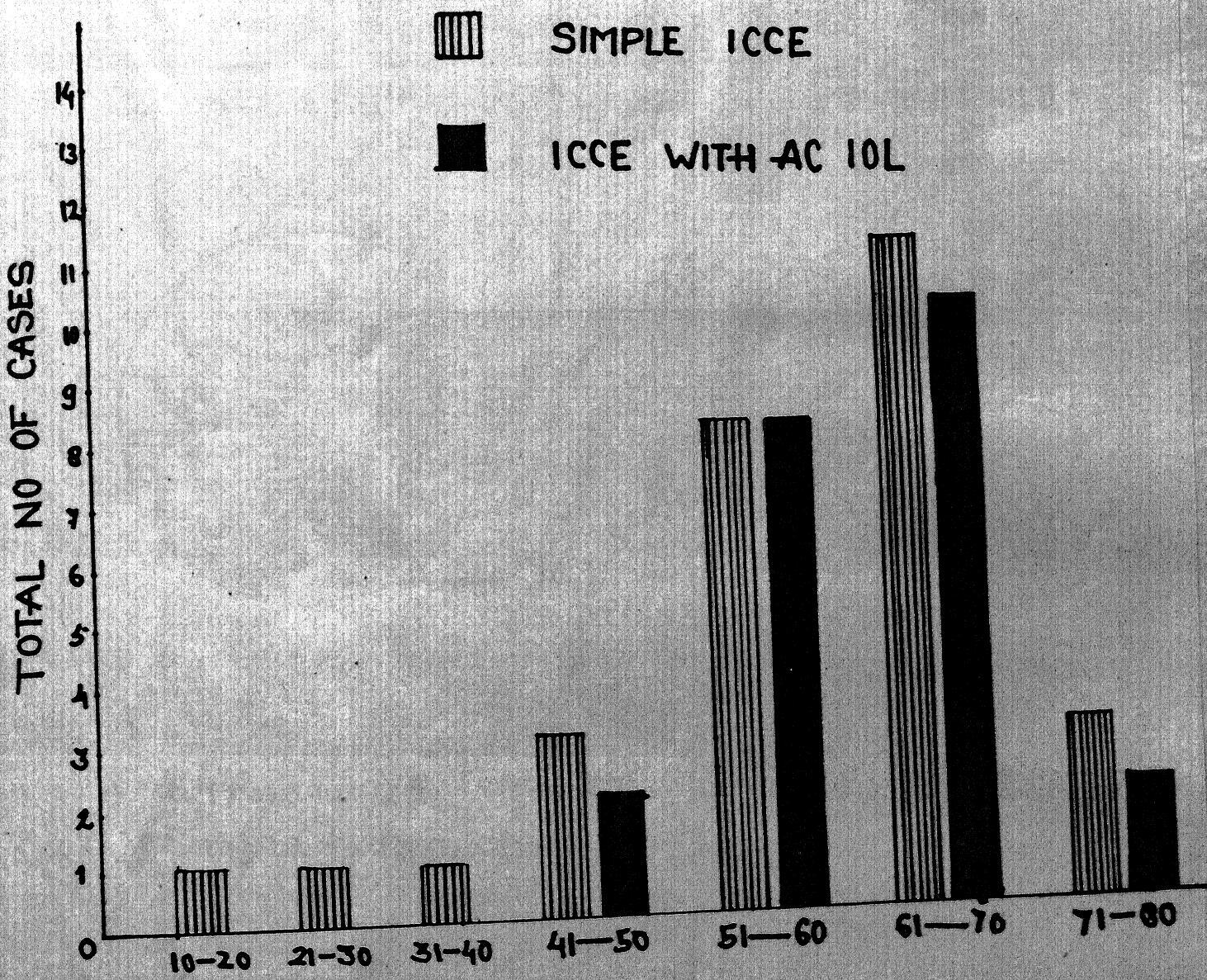

AGE DISTRIBUTION [IN YEAR]

  MALE

  FEMALE

  MALE

  FEMALE



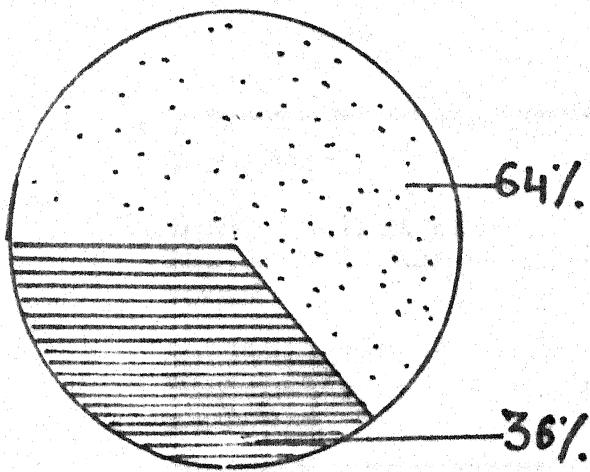

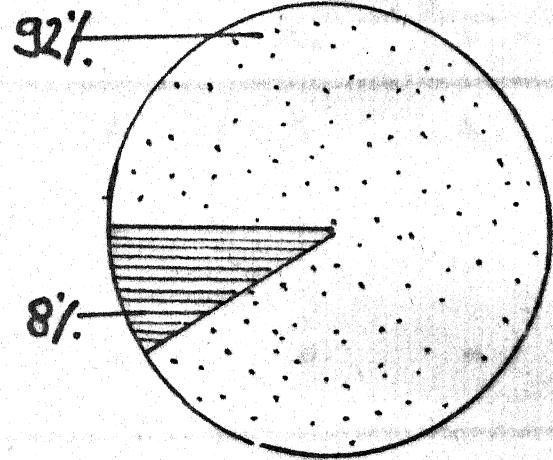

WITHOUT IOL
(Simple catarat Extraction)

WITH IOL

SEX DISTRIBUTION

In group B (ICCE with IOL implant) the youngest patient was 18 year old and eldest 74 year old. The average age was 61 years. The total number of females were 2 and males 23.

Table 4
Operative Complications

| Complications | Group A No. | Group B No. |
|---|----------------|----------------|
| Hyphema | 1 | 4 |
| Incorporation of heaptic into the wound | - | - |
| Splitting of Descemet's membrane | - | - |

Note: Cases with retrobulbar haemorrhage, vitreous loss and accidental extra capsular extraction or rupture of capsular membrane were excluded from the study.

Hyphema was encountered in one case in group A and one case in group B. Bleeding subsided after 2-3 minutes in both the cases. Some difficulty was experienced in placing IOL into the anterior chamber. There were no other complications during operation in both the groups. Cases who sustained retrobulbar haemorrhage, vitreous loss or vitreous in anterior chamber and unplanned extra capsular extraction or rupture of lens capsule were excluded from the present study.

Table 2
Early Post-Operative Complications

| Complications | Group A No. | Group A % | Group B No. | Group B % |
|-------------------------------------|----------------|--------------|----------------|--------------|
| Striate Keratitis | 5 | 20 | 6 | 24 |
| Corneal oedema | 1 | 4 | - | - |
| Flat or Shallow anterior chamber | 1 | 4 | - | - |
| Hyphema | 1 | 4 | 2 | 8 |
| Iridoциклит | 1 | 4 | 4 | 16 |
| Raised intraocular pressure | - | - | - | - |
| Iris tuck | - | - | 1 | 4 |
| Riding of pupillary Margin over IOL | - | - | 1 | 4 |
| Precipitate deposits - on the IOL | - | - | 2 | 8 |
| Pigmentary deposits | - | - | 3 | 12 |
| Distortion of pupil | - | - | 2 | 8 |
| Pupillary capture | - | - | - | - |
| Choroidal detachment | - | - | - | - |

Striate Keratitis was found more in IOL implanted cases (24%) than nonimplanted eyes (20%). It disappeared in all cases within a week excepting two cases of group B in which striate Keratitis persisted for longer period and took 2 weeks. These were the cases requiring more manipulation during IOL implantations.

Mild degree of corneal edema was noticed in one case of group A, which subsided within a week. There was no such occurrence in any case of group B.

Flat or shallow anterior chamber was encountered in one eye of group A. The occurrence of hyphaema was more in IOL implant group than non-implanted cases. In one case of IOL implant, the blood got organised on the surface of the IOL however it disappeared within a month. In all other cases blood disappeared from anterior chamber within one week.

The incidence of iridocyclitis was more in IOL implant cases (16%) as compared to nonimplant case (4%). It was mild in nature in one case of group A and two cases of group B. Whereas moderate in nature in two cases of IOL implant (Group B). Iridocyclitis disappeared in 2 to 4 weeks period when aggressive therapy was instituted in the form of subconjunctival injection of Decadron, Atropin, and Genticyn along with topical cycloplegic mydriatic, antibiotics and corticosteroids and systemic antibiotic, antiinflammatory

(Brufen 400mg 1 TDS) and corticosteroid (Prednisolon) drugs.

Iris tuck was observed in one case of IOL implant, distortion of pupil was seen in two cases of group B. There were pigmentary deposits on the IOL surfaces in three cases (12%) when examined with slit lamp. Pigmentary deposits disappeared within 4 weeks. In one case of IOL implant the pupillary margin was seen overriding on the upper part of the IOL. Precipitate deposits were observed in two cases which were associated with iridocyclitis.

Table 6
Complications in late postoperative period

| Complications | Group A No. | Group B No. |
|--|----------------|----------------|
| Endothelial corneal dystrophy | - | - |
| Cystoid Macular edema (CME) | 1 | 4 |
| Retinal detachment | - | - |
| Iris atrophy | - | - |
| Uveitis, Glaucoma, Myphamia (UGM) syndrome | - | - |
| Adhesion between iris and IOL | - | - |
| Persistent Iritis | - | - |
| Flashing of light | - | 2 |
| Tenderness | - | - |

During follow up of six weeks period cystoid macular edema (CME) was encountered in one case (4%) of group A. There was no such occurrence in IOL implant group. Two cases with IOL implant group persistently complained of flashing of light in front of the eye till 3 months, which gradually subsided. There was no occurrence of corneal endothelial dystrophy, uveitis, glaucoma, hyphaema (UGH) syndrome, retinal detachment, formation of adhesion between hyptic and iris and iris atrophy in any case.

The number of complications were high in IOL implant group as compared to non implanted eyes. Complications were seen in more number of cases in group B than group A (Table 7).

Table 7

| Number of Complications | Group A | | Group B | |
|---|---------|----|---------|----|
| | No. | % | No. | % |
| Total number of complications | 11 | 44 | 24 | 96 |
| Total number of eyes having complications | 5 | 20 | 8 | 32 |
| Eyes with more than one complication | 3 | 12 | 5 | 20 |
| Eyes without complications | 20 | 80 | 17 | 68 |

Table 8

Visual acuity results after correction with spectacle lenses.

| Visual acuity | Group A | Group B |
|---------------|---------|---------|
| 6/6 - 6/12 | 18(72%) | 20(80%) |
| 6/12- 6/24 | 6(24%) | 5(20%) |
| 6/36- 6/60 | 1(4%) | - |

When visual acuity was observed after correction with glasses 6 weeks after operation, 80% cases of IOL implant achieved 6/12 or better vision as compared to 72% cases without IOL implant. 6/24 or better vision was achieved by 20% cases of IOL implant as compared to 24% cases without implant. In one case without IOL implant the visual acuity remained 6/60 due to cystoid macular edema. The vision of the patient improved to 6/36 when systemic corticosteroid was administered for two weeks. In 16% cases (Table 9) with IOL implant, did not require any correction for distant vision, 35% required spherical correction upto ± 2 whereas 44% required spherical correction along with cylindrical correction upto ± 2.0 . One case with IOL implant required high cylindrical correction (-10 sph/ -40 cyl axis 55° 6/9). This was the case in which riding of



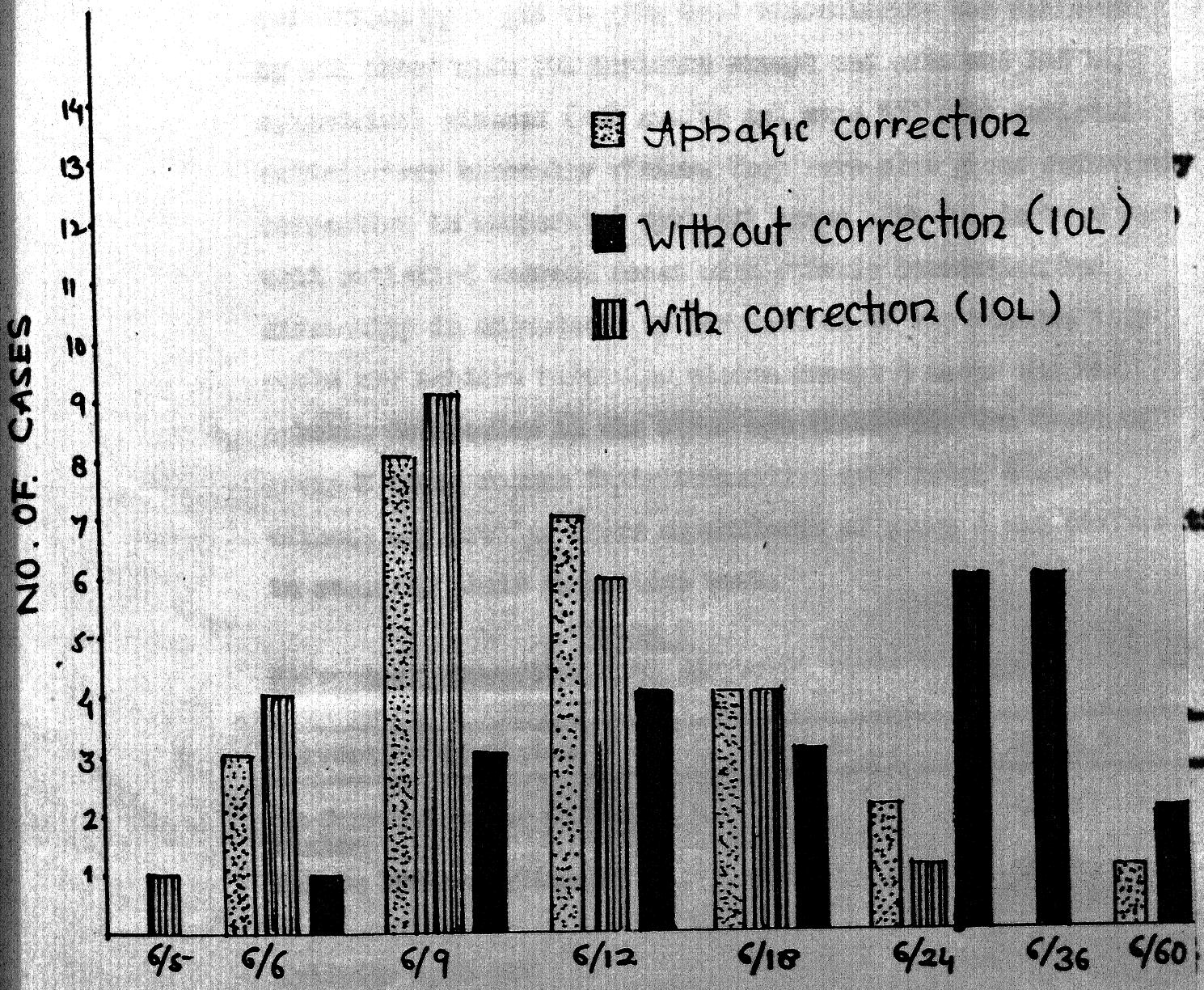

VISUAL-ACUITY

pupillary margin over IOL occurred. In aphakic correction (group A 60% cases required only spherical correction whereas 40% cases required spherical correction along with cylindrical correction upto $\pm 2D$ to $\pm 4D$. Good binocularly was achieved by all cases with IOL implants except one case who had high cylindrical glasses ($-1D$ sph/ $+3D$ cyl axis 55° 6/9) achieved satisfactory binocular vision. They were also given refractory correction in unoperated eye. All cases with IOL implant were well satisfied whereas cases with aphakic correction had difficulty in adjustment to new function of the vision. They could not achieve binocular vision except 4 cases who had aphakic correction in the other eye (Table 9). The cases of group B could resume their respective work after 6 weeks without any problem where as patients of group A had difficulties in resuming their respective work.

Table 9
Refractory correction with different types of lenses.

| Correction of vision | Group A | Group B |
|----------------------------------|-------------------------------|---|
| No Correction for distant vision | - | 4(16%) |
| Sphere but no cylinder | 19(67%) | 9(33%) |
| Cylinder upto $\pm 2D$ | 10(40%) | 11(44%) |
| Cylinder above $\pm 2D$ | - | 1(4%) |
| Binocularly | 4(16%) (Bilateral aphakia) | With -2D sph/ -4D cyl axis 55° 6/9 |

oooooooooooooooooooo



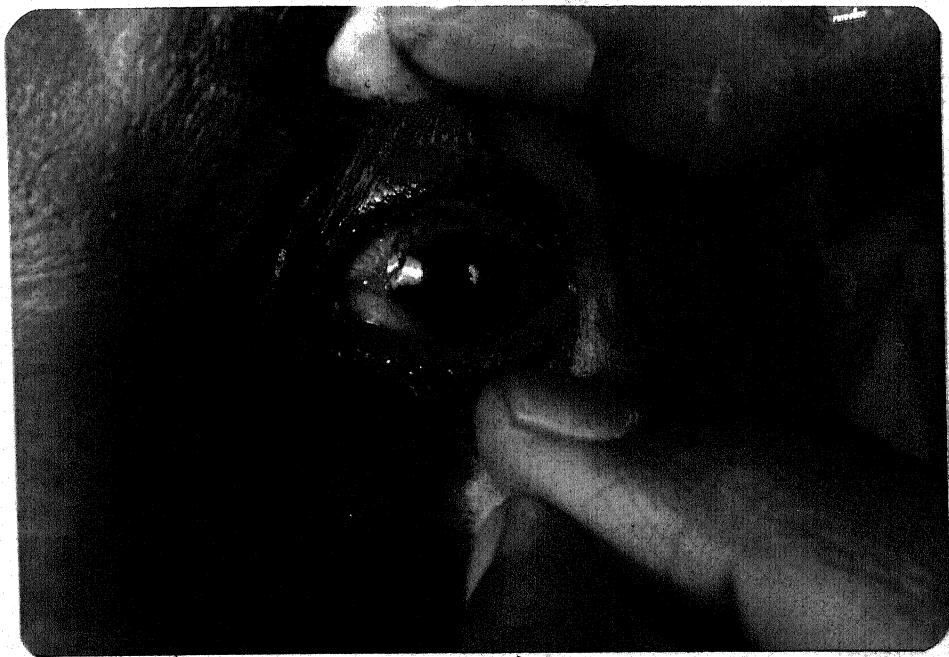

**INTRAOCULAR LENS IMPLANT IN THE ANTERIOR CHAMBER (ON 5th
POSTOPERATIVE DAY - MILD CIRCUMCILIARY CONGESTION PRESENT)**



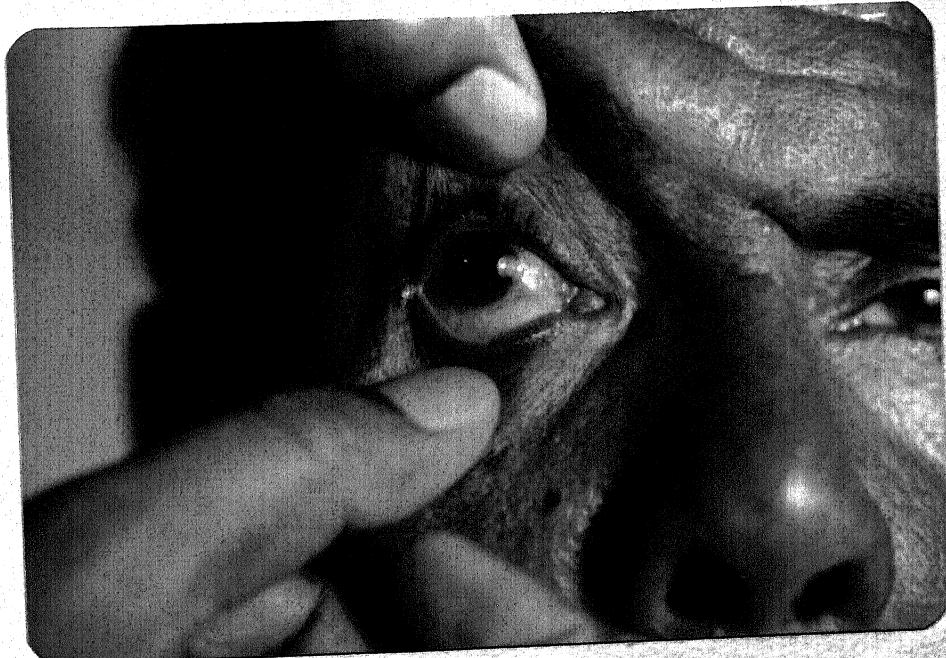

**INTRAOCULAR LENS IMPLANT IN THE ANTERIOR CHAMBER (RIGHT EYE,
VISION 6/6 WITH CORRECTION 20 WEEKS)**



A CASE WITH IRIS TUCK IN ANTERIOR
CHAMBER INTRA OCULAR LENS IMPLANT
(VISION 6/9 WITH CORRECTION AT 8
WEEKS)



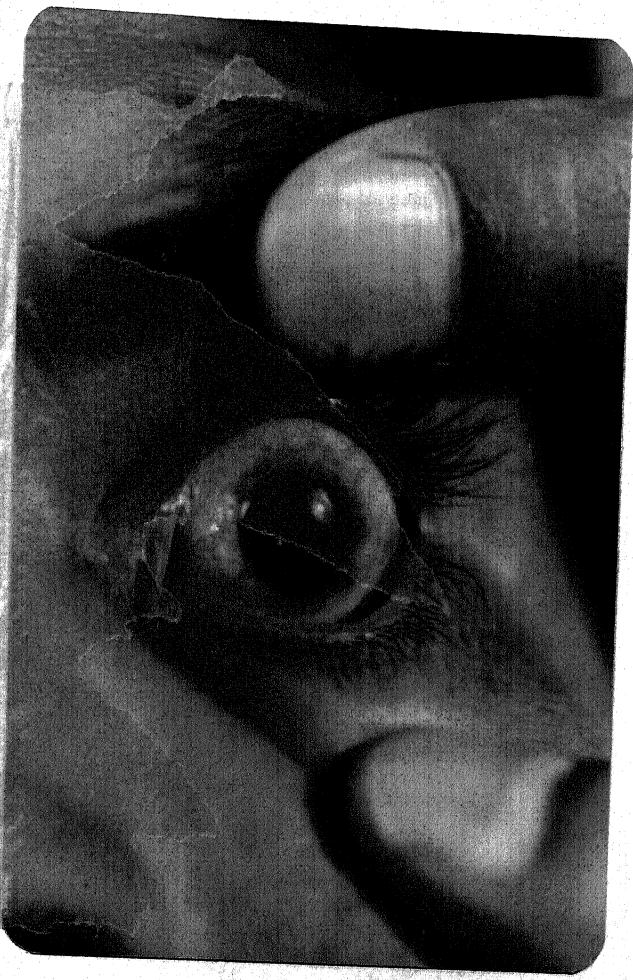

ANTERIOR CHAMBER INTRAOCCULAR LENS.
PLACED IN PATIENT WITH TRAUMATIC
CATARACT AND INJURY TO THE IRIS
(VISION 6/6, WITHOUT CORRECTION, AT
10 MONTHS)



DISCUSSION

DISCUSSION

The cataract is mainly problem of old age. Surgical intervention is the only remedy of cataract. The quality of vision obtained after cataract extraction and intracular lens implantation, more or less closely resembles that of a phakic eye than the vision obtained by any other method of aphakic correction i.e., spectacles and contact lenses.

There have been variable number of complications associated with intracular lens implantation which are reported to be higher than simple cataract extraction.

Since 1949, when Ridley first implanted an IOL into the posterior chamber, there have been tremendous innovative changes from time to time in the field of intracular lens implantation. Ridley reported higher incidences of complications of intracular lens implantation during his earlier series which were high post-operative Myopia (-150 to -200), severe post-operative reaction, iritis, occlusion of the pupil due to dense inflammatory membrane, opacification of posterior capsule, loss of anterior chamber, hyphema, secondary glaucoma, iris atrophy from pressure of hyphaem.

intracocular lens (PIOL), decentring and dislocation of intracocular lens. The complications of Ridley's IOL implantation led to inception of anterior chamber IOL implantation, first by Baron 1952, Anterior chamber intracocular lens implantation of that time also resulted into high rate of complications mainly corneal decompensation. Further discovery took place and iris clip or iris fixed lens came into existence, in 1958, first by Binkhorst. Iris clip or iris fixated lenses were widely used until 1978. These lenses were also associated with high incidences of complications, mainly iritis, iris atrophy, dislocation of lens, pigment dispersion and poor pupillary play. Hence the use of iris supported iris clip lenses declined abruptly thereafter. Since 1980 anterior chamber lenses and posterior chamber lenses have been widely used. The advantages of anterior chamber lenses are many, as they can be used in cases of intracapsular or extracapsular cataract extraction, can be implanted primarily or secondarily and easy to place without sophisticated equipments. In trained hands the anterior chamber lens implantation give excellent results. In the present study the complications in simple cataract extraction of 25 patients have been compared with the complications in

25 cases of cataract extraction along with intracocular lens implantation in the anterior chamber. The minimum period of followup has been 6 months and maximum 10 months. Average follow up remained 7 months.

OPERATIVE COMPLICATION

The operative complications were observed equal in both the groups. Hyphaema was encountered in 4% cases in each group. In simple cataract extraction (ICCE) the incidence of hyphaema have been described, 7.1% and 4.7% by Oxford cataract treatment and evaluation team (OCTET, 1984) and Ghosh A., Payman respectively. Whereas the incidence in ICCE with IOL implantation have been reported 12.3% (Subhash P. Kadam 1987) and 2% (AJO 1989). Cases associated with retrobulbar haemorrhage are ideally postponed (Ghosh A., Payman, Edward Duke Elder, Nikhil C., Kaushik 1983, Subhash P. Kadam 1987). Vitreous loss or vitreous in anterior chamber during operation may lead high incidence of postoperative complications in both type of cases i.e. simple cataract extraction and cataract extraction with IOL implantation. The complications include cystoid macular oedema, peaked or updrum pupil, endothelial corneal dystrophy and retinal detachment (Alper, Fischner 1985) when vitreous pressure is high or there is positive iris vitreous pressure into the anterior chamber it is difficult to implant an IOL into the

anterior chamber although with visilon such problem is minimized (S. Tony Fernandez, 1986) unplanned extra capsular extraction or accidental rupture of capsule results in post-operative opacification of capsule. Therefore above mentioned cases were excluded from the present study.

POST OPERATIVE COMPLICATIONS

Corneal complications mainly striae keratititis were more in anterior chamber intraocular lens implantation (24%) as compared to simple cataract extraction (20%), although there was no significant difference between the two groups. These findings are in accordance with Daljit Singh et al (1984) - 16.1% (with IOL), O.P. Billere et al (1986) - 19.32 and 29.5%, N.S.D. Jaju (1983) - 16.6% and S. Tony Fernandez 20.1%. However R.K. Mishra et al (1985) reported this incidence to be 23% in simple cataract extraction and 70% (Mild to Moderate) in the IOL implantation which is quite higher. Higher incidences are also reported by N.C. Nahata (1983) - 75% (in IOL cases). This could be with either no use of visilon, more manipulation during surgery or improper formation of anterior chamber during surgery. Contrary to it lower incidences have been reported

by Vilas Bidaye (1983) 2%, and Subhash P. Kadus (1987) 4.4% which are too low and needs no explantation.

The incidence of corneal oedema was 4% (one case) seen in simple cataract extraction. It signifies occurrence of trauma to endothelium during surgery. However no corneal oedema was seen in any case of IOL implant. The incidence given in literature is variable. Oxford cataract treatment and evaluation team (OCTET 1984) found 0.003%, Ghalem A., Payman found in 1% out of 500000 operation, J.F. Acheson et al (1980) reported 9% in cases of simple cataract extraction. In intracocular lens implant cases the incidence of corneal oedema have been reported by C.P. Billere (1986) 7.9% (in rigid IOL) and 16-72% (flexible IOL), H.C. Nahata (1984) 75% and in Surgidev closed loop IOL (Arch Ophth, 1987) 12%.

The incidence of hyphaema was more in group B (6%) than group A (4%). In simple cataract extraction without IOL implant the incidence of hyphaema was slightly higher in comparison with Oxford cataract treatment and evaluation team (1984) who figured 0.002%, J.F. Acheson et al (1980) found 2.1%, L.M. Middappa et al (1985) found 2.7%, Arun Mathur et al found 1.11%, whereas figure 6% of P.N. Nagpal (1985) is higher. The hyphaema in this serial of our study was small, disappeared within one week.

and needs no special comment.

In IOL implant group Subhash P. Kadam (1987) S. Tony Fernandez (1986), Daljit Singh (1985), Arch Ophth 1987, reported 2.1%, 4.3%, 6.5% and 12% respectively. All these studies are lacking control group. These complications are comparable to our present series of study in IOL implant group. In present study and the review of literature shows a definite higher incidence of post-operative hyphaema in IOL implant group in comparison to the simple lens extraction group. This hyphaema resolved in all the cases within one week except in one case of IOL implant having persistent of organised blood on anterior surface of lens. This organised blood also disappeared in one month leaving no adverse effect on vision.

Incidence of iridocyclitis was more with IOL implants (16%) than simple cataract extraction (4%), may be because of excessive manipulation, surgical trauma to iris or mechanical foreign body irritation by the implant itself. R.K. Mishra et al (1985) reported 22% (Mild to moderate) in simple cataract extraction and 22% mild and 63% moderate in IOL implant cases. In simple cataract extraction Daljit Singh (1981) P.N. Nagpal (1985), Arun Mathur et al and OCTET (1984) reported 3.4%, 6%,

8.93% and 0.6% respectively, whereas in IOL implantation O.P. Billare (1986), Vilas Bidye (1988), Subhash P. Nadam (1987), N.C. Mahata (1983), Daljit Singh et al (1983) S. Tony Fernandes (1986) and N.S.B. Raju (1985) reported 9.8%, 2%, 11.6%, 20%, 11.5%, 6.6% and 8% respectively. The higher incidence of iridocyclitis in IOL implant group is comparable to most of the authors report and resolved with medical treatment in our series leaving no adverse effect.

Shallow anterior chamber is rarely encountered if proper corneoscleral sutures are applied to prevent wound leakage during early postoperative period. In simple extraction Ghosh A, Peyman figured 4%, Oxford cataract and evaluation team (1984)-0.5%, Laxmi Rao et al (1980)-7.9%, R.T. Mashati et al (1982)-0.5%, I.M. Muddappa (1986)-5.3% and 2.7%, H.K. Singh et al (1981)-12.2% and Arun Mathur et al reported 0.67%. Our figure of 4% in cases of simple cataract extraction fall in these group. This was attributed to the history of trauma in the eye on 2nd day. The anterior chamber was again formed on next day. Occurrence of shallow anterior chamber in IOL implant group have been reported only by few authors.

like Daljit Singh et al (1985) who reported 1.6% and S. Bharti et al reported 1.5%. We did not come across such incidence in our study. Collapse of anterior chamber in IOL implant group may lead to serious complication due to the damage of corneal endothelium by implant. But such serious complication can be avoided by proper stitching of wound during surgery, formation of anterior chamber with visilon itself, proper protection of eye in post operative period.

Tucking of iris is a common finding in anterior chamber lens implantation. The incidence have been reported more in rigid anterior chamber IOL as compared to flexible loop anterior chamber IOL. R.K. Mishra et al (1985) reported 15%, O.P. Billare found 22.02% (rigid IOL) and 8.19% (flexible IOL), Subhash P. Nadam (1987) reported 4.4%. Our figure of 4% is in accordance with the above figures. The patient showed no adverse effect postoperatively in follow up.

The incidence of riding of pupillary margin on IOL was found to be 4% in the present study. The figure is slightly higher than the figure reported 2% by R.K. Mishra et al (1985). The riding of pupillary margin on

IOL led to slight tilting of lens and high degree of astigmatic correction was needed in this patient. As the patient's visual acuity was good after correction with astigmatic glasses, no surgical manipulation was attempted. The riding of pupillary margin disappeared after 8 weeks of follow up.

The riding of pupillary margin is not serious complication and may disappear spontaneously after some time as seen in our case, yet it can be avoided by use of strong miotic after cataract extraction and before IOL implant is placed.

The incidence of pigment deposit was seen only in IOL implant cases. In present study the figure of such occurrence was 12% which is similar to figure 13.11% as reported by G.P. Billere whereas R.K. Mishra et al (1985) reported quite high incidence (30%). These pigments disappeared in all cases within one month, but no effect in vision and may be attributed to iridocyclitis in these cases.

Deposition of precipitates were found in 6% cases in our study. This figure coincides with 7% as reported by R.K. Mishra et al (1985), these deposits were seen on examination by binocular loupe and were among

the three cases of pigmentary deposits seen by slit lamp. They require no special comment.

Incidence of cystoid macular edema was only seen in 4% cases of simple cataract extraction. Our figure of 4% is slightly higher than the incidence of 2% reported by P.N. Nagpal and 3% by J.F. Acheson (1988). On the other hand this incidence of our study is lower than R.K. Mishra et al and Jaffe et al who reported 9% and 8.5% respectively. There was no such occurrence in IOL implant group in the present study. In IOL implant group J. Watts (1984) reported 2.2%, R.K. Mishra reported 15.8%, Daljit Singh (1982) 2-3%, N.C. Mahata (1985) reported 5% and Surgidev closed loop IOLs (Arch ophth 1987) was reported 13%.

Symptoms like disturbances in looking at light and shiny objects were seen only in IOL implant group in 8% cases. These symptoms appear due to optical characteristics of intraocular lens, which causes internal reflexion of light. S. Tony Fernandez reported such incidence of disturbances in looking at light in 33% and having shiny objects in 5% cases. Jonathan N.

Frantz also reported in 3% cases. These symptoms also disappeared in all cases of our series within 2 months with the adaptation of patients to these problems.

VISUAL ACUITY

Visual acuity results were better in IOL implant group than the cases of aphakic correction of simple cataract extraction.

In group B (IOL) 80% cases achieved 6/12 or better vision as compared to 72% of group A (non implant). Rest of the cases of IOL implant achieved 6/24 or better vision whereas 4% of nonimplant group could obtain only 6/60. Cystoid macular oedema was attributable to poor vision in such case.

In the present study the percentage of aphakic corrected cases (non implant group) achieving 6/12 or better vision were similar to P.N. Nagpal et al who figured 73% and Layman Rao figured 69%, whereas figures of J. Watts (1984)-83% and OCTET-80% are superior to our results.

In IOL implant cases the percentage of cases achieved 6/12 or better vision were better than S. Tony Fernandez who reported 70%, Vilas Bidaye reported 64% and N.C. Nahata (1985) who found 60%. Our figure coincide with R.K. Mishra et al-81% and O.P. Billere -78% whereas

reports of J. Watts -92%, Y.M. Paranjpe -84% and S. Bharti et al -90% are better than our results.

Binocular vision was obtained by almost all cases of group B as compared to 16% cases of group A. These 16% cases of aphakic correction, were having aphakia in the other eye also whereas cases with normal eye or immature cataract in the other eye developed diplopia. In IOL implant cases, the patients were well satisfied as far as their binocularity and visual acuity was concerned. These patients did not face any problem after 6 weeks as compared to nonimplanted eyes having aphakic correction.

CONCLUSION

CONCLUSION

The present study has been carried out to compare the complications in cataract extraction with and without anterior chamber intraocular lens implantation and to evaluate the use of anterior chamber intraocular lens implant.

The following conclusions are drawn:

1. The incidence of complications like hyphaema, iridocyclitis, striate keratitis are higher in aphakia with intraocular lens implants but can be treated with medical treatment, leaving no adverse effect.
2. Complications like iris tuck, overriding of pupillary margin over IOL, distortion of pupil are problems sometime faced in aphakia with intraocular lens implant but with no adverse effect on the prognosis.
3. Flashing or glaring of light are more commonly seen in aphakia with intraocular implant but patient easily adopts to it within two months.

4. Corneal complications like endothelial corneal dystrophy, uveitis, glaucoma, hyphaema (UGH) syndrome, persistent iritis, iris atrophy, adhesion between iris and IOL, are commonly reported complications in aphakia with IOL implant but no such incidence occurred in any of our series with the follow up period of 6-10 months. This require more prolong follow up.
5. Visual acuity, binocular vision, no enlargement of image and better field of vision are certain greater advantages in aphakia with intracocular lens implant.
6. In selected cases anterior chamber intraocular lens has many advantages and comparatively not much of risk involved.

BIBLIOGRAPHY

BIBLIOGRAPHY

1. Acheson, J.P., McHugh, J.D. et al. : Changing pattern of early complication in cataract surgery with new technique, Br. J. Ophthalmol., 72, 981-984, 1988.
2. Angra, S.K. : Are anterior chamber IOL on their way out ophthalmic news and views 3, 95, 1989.
3. Apple, D.J., Olson R.J. : Closed loop anterior chamber lens, Arch ophthalmol 1987, 105, 19-20.
4. Apple, D.J., Nick Nemalis : Complication of intracocular lenses : Historical and Histopathological review, Surv. ophth., 29, 1-47, 1984.
5. Apple, D.J., Loft field K. Am. Intracocular implant Soc. J.
6. Anis A. Y. : Principles and evolution of intraocular lens implantation.
7. Alpar J.J. : Guide lines for indications in intracocular lens implantation and selection of the proper lens, ophthalmic surg 5 (94) 31-46, 1973.

8. Ashton, H., Beberg-ANS J. : Pathology of aphakic eye containing an anterior chamber implant. Br. J. Ophthalmol 45, 543, 1961.
9. Ballin, N. : Iris erosion with Leiske lens. J. Am. interoculimplant Soc, 1922, 8, 153.
10. Bharti S., Bharti B., et al : Experience with over 100 anterior chamber intracocular implant. All India ophthalmol Soc. J. 1985.
11. Millere G.P., Kharlam N.A., et al. : Comparative study of Intracocular lens implants. All India Ophthalmol Soc. J. 1986.
12. Bidaya, Vilas : All India Ophthalmol. Soc. J. : 1988.
13. Bettman J.W., Medicolegal hazard of lens implantation Am. J. Ophth 85, 496, 1973.
14. Benjamin S.W. : Comparison of intracapsular and extracapsular cataract extraction with and without lens implantation. Am. Intracul. implant Soc. J. 3, 202, 1971.
15. Berroquer, J. I. : Trans Ophth Soc UK, 76, 557-552, 1956.

16. Bayrash K.A, Polar A. : A glass intracocular lens. Am. J. Ophth. 88, 556, 1979.
17. Bonnard P Congenital cataract and intracocular lenses. Am J. Ophth. 95:511, 1983.
18. Binkhorst, C.B. : Results of implantation of intracocular lenses in unilateral aphakia. Am. J. Ophth. 49, 703:1060.
19. Brzoznick G.H. : Dye containing anterior chamber acrylic implant pathological complication. Arch Ophthalmol 82, 726, 1969.
20. Brown, S.I. ; Kitano S ; Arch Ophthalmol 75, 518:1966.
21. Chayce, D.P. : An Intracul. implant Soc. J. 4(2) 22: 1970.
22. Chayce, D.P. : Anterior chamber implant past, present and future. Am. Intracul. implant Soc. J. 8(1) 42:1982.
23. Complication of semiflexible closed loop anterior chamber intracocular lenses. Arch. Ophth. 105, 52-52:1987.

24. Clayman, H.N. Jaffe, N.S. : Am. J. Ophth 82, 990, 1979.
25. Curtin, V. : Retinal detachment with intraocular lenses. Trans Ophthalmol Soc. J. 30, 49, 1978.
26. Cameron J.D. : Transcorneal extrusion of an intraocular lens, Ophthalmology 90, 404 : 1983.
27. Drew R.C. : Ophthalmology 85, 164-173:1978.
28. Drew R.C. : Intermittent touch syndrome. Arch. Ophthalmol. 100, 1440 : 1982.
29. Drew R.C. : Ophthalmology 90, 301-310, 1983.
30. Drew R.C. : Ophthalmology 90, 301-310:1983.
31. Duffin R.M. : Arch Ophthalmol 101, 1429, 1983.
32. David Miller, Nasal : IOL movements. Am. J. Ophthalmol 97, 6:1986.
33. Duke Elder, Stewart : System of Ophthalmology 62-291:1976.
34. Endophthalmitis with cataract extraction (editorial) Br. J. Ophth. 40, 1959.

35. Fechner's Intracular lenses.

36. Fernandes, S. Tony : Proceedings of 47th conference held at Madras, All India Ophth. Soc. J. 1969.

37. Galin M.A. : Retinal detachment in pseudophakia Am J. Ophth 68, 49-51, 1979.

38. Gass J DM : Cystoid macular oedema and Papilloedema following cataract extraction, Arch. Ophth. 76, 646-651, 1966.

39. Gording D.H., Polley, R., et al. : Am. J. Ophthalm. 88, 902, 1979.

40. Cholan A., Peyman : Principles and practice of Ophthalmology.

41. Hanish S.J., Lamberg R.L. : Malignant glaucoma following cataract extraction and intracular lens implant. Ophthalmic Surg. 13(9) 713:1982.

42. Hillae Rita : Br. J. Ophthalm. 1976, 60, 283.

43. Jeff, N.S. P Results of impsocular lens implant surgery. Am J Ophth, 85, 13-23:1978.

44. Jeff, N.S. : Cataract surgery and its complication, St. Luis C.V. mabey 1984.

45. Kadua, Subhas P. : Proceeding of 45th Annual Conference, All India Ophth. Soc. J., 1986.

46. Kaplan et al : Ptosis following cataract surgery. Br. J. Ophth. 73, 283, 1989.

47. Kaushik, Nitish C : Ind. J. Ophth. 1983 (Spl).

48. Kraff N.C. : Arch Ophthalmol 98, 1782, 1980.

49. Kratzke et al : Am. J. Ophth. 97, 61986.

50. Liebergig T, J. Am. J. Ophthalmol 97, 32-39:1984.

51. Miami study group : The cystoid macular edema in aphakic and pseudophakic eyes. Am. J. Ophth. 90 677:1980.

52. Mishra R.K. et al : Long term follow up of anterior chamber IOL. All India Ophthalmol Soc. 1989.

53. Nasier M.A. : Am. J. Ophthalmol 133, 1-2:1977.

54. Maddappa, I.M. : Ind. J. Ophth. 1989.

55. Mahata N.C. : Anterior chamber intracocular lens implantation. Ind. J. Ophth. 31, 1983.

56. Norman, Hendry H : Am. J. Ophth. 97, 191984.

57. Nagpal, P.N. et al : Out Patient Cataract surgery. Ind. J. Ophth. 31, 3, 1983.

58. Harveyan, Izumi et al : Implantation cyst in anterior chamber after cataract surg. Ind. J. Ophth. 31, 824, 1983.

59. Oxford Cataract treatment and evaluation team. Br. J. Ophth. 70, 419; 1986.

60. Paranjpe Y.M. et al : Intracular lens implant in Indian eyes. Ind. J. Ophth. 31, 853; 1983(Spt).

61. Parcival S.P.B., Anand V. : Br. J. Ophth. 67, 43, 1983.

62. Pettit T.H., Olson R.J. : Arch. Ophth. 98, 1025, 1980.

63. Price N.I. et al. Ptosis following cataract surgery. Br. J. 75, 285, 1989.

64. Radius R.C. et al : Pseudophakia and intracular pressure. Am. J. Ophth. 97, 732, 1984.

65. Raju N.S. : Comparative study, anterior chamber lens implant, Pydirov lens implant, Ind. J. Ophth. 31, 954, 1983(Spl).

66. Cooper Hall : Cataract extraction and IOL.
Recent advances in ophthalmology by Davidson
1985.
67. Singh, D.J. : Ind. J. Ophth 31, 140, May 1982.
68. Singh, D.J. et al : Ind. J. Ophth, Sept. 1983.
69. Sanders D.R., Kraft, H.C. Arch Ophth, 100, 188,
1982.
70. Scammon D.J., Goldberg D.C. Br. J. Ophth. 64,
620, 1980.
71. Schaefer H.G. : Arch Ophth 89, 293, 1973.
72. Slawors R. : Foreign body reaction against
introcular lenses. Am. J. Ophth 97, 743:1984.
73. Smith, J.A. : Effects of introcular lens on
introcular pressure. Arch. Ophth 94, 1291:1976.
74. Stuck W.J.: Am. J. Ophth 84, 769, 1977.
75. Stuck W.J. : Am. J. Ophth 96, 304, 1983.
76. Strampalli, B. : Anterior chamber lenses. Arch
Ophth 66, 12, 1961.

77. Stark W.J., Wirthern D.M. : The FDA report on intracocular lenses. *Ophthalmology*, 90, 311, 1983.

78. Sugar J. : Arch ophth 96, 449, 1978.

79. Taylor D.M., Sacha, J.W. : Aphakic cystoid macular edema, long term clinical observation. *Surv Ophthalmol* 29, 437, 1984.

80. Thurnas William N. : Intracocular lenses and endothelium. *Am J. Ophthalmol* 97, 1, 1984.

81. Van Buskirk E.M. : Am. J. Ophthalmol, 95, 95, 1983.

82. Walker J.R. et al : Br. J. Ophthalm, 67, 641, 1983.

83. Watts, J. : Retrospective comparison of lens implant Surg and extract surgery. *Br. J. Ophthalm* 70, 415, 1986.

84. Whitted Barret : Endothelial cells loss with IOL. *Am. J. Ophthalm* 157, 95, 1984.

85. Zaidman G.V. et al : Post operative pseudophakic bacterial endophthalmitis. *Am. J. Ophthalmol* 93, 218, 1982.

APPENDIX

PROTOKOL FOR EXAMINATIONCASE NO.Details of Patient

1. Name of Investigator:

1. Name

2. Surgeon I/C.

2. Age/Sex.....Md/Bsd....

3. Place: Medical College,
Hospital Jhansi
Dept. of Ophthalmology

3. Address

4. Occupation

5. Socio Economic Status

6. In habit of taking
any intoxicantA.PRESENTING SYMPTOMS:

- 1.
- 2.
- 3.

B. A brief history of present illness:

PAST HISTORY:

- H/O Diabetes
- Hypertension
- Any other : _____

Family History :Examinations:General examination

- CVS
- Respiratory System
- CNS
- Abdomen

LOCAL EXAMINATION

| | Rt. | Lt. |
|---------------------|--|-----|
| 1. Facial Symmetry | | |
| 2. Eye brows | | |
| 3. Eye Lashes | | |
| 4. Eye lids | | |
| 5. Conjunctiva | <ul style="list-style-type: none"> - Bulbar - Limbal - Palpebral - Intermarginal strip | |
| 6. Cornea | <ul style="list-style-type: none"> - Size - Shape - Surface - Curvature - Lustre - Transparency - Sensitivity | |
| 7. Anterior Chamber | | |
| (i) Depth | Normal/Shallow/deep | |
| (ii) Contents | <ul style="list-style-type: none"> - Colour - Nature - Flare if any | |
| 8. Iris | <ul style="list-style-type: none"> - Colour - Surface - Pattern - Atrophy (if any) | |

9. Pupil

- Size
- Shape
- Colour
- Reaction to light
 - Direct
 - Consensual

10. Lens

- Position
- Transparency
- Any other finding

11. Visual acuity Rt. Lt.

12. Digital tension

13. Tonometry Schiotz :
Appplanation :

14. Fundoscopy :

15. Gonioscopy :

16. Perimetry :

17. S/L examination :

18. Refractory error - Primary refractive
 - Retinoscopy

19. Diagnosis :

INVESTIGATION :

- (1) Urine examination
- (ii) Blood routine examination
- (iii) Blood Sugar

OPERATIVE HISTORY

1. Date of operation :
2. Type of anaesthesia
3. Type of Surgery :

4. Use of visilen :

5. Type of lens implantation :

- Power of the lens :

6. Complications

| Type | Rupture of lens | Vitreous Prolapse/ loss | Hyphema | Iris injury | Any other |
|------|-----------------|-------------------------------|---------|----------------|--------------|
|------|-----------------|-------------------------------|---------|----------------|--------------|

best opportunity because the
area has been developed by
the government and the
people are very poor.